# Uvea:
# Iris, Ciliary Body, and Choroid

Denise Goodwin, O.D., F.A.A.O.

1

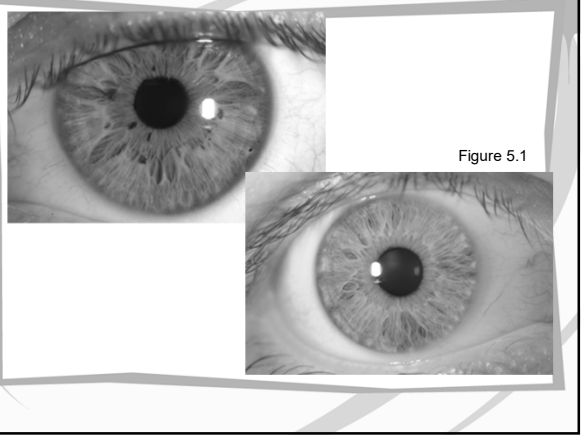


Figure 5.1

2

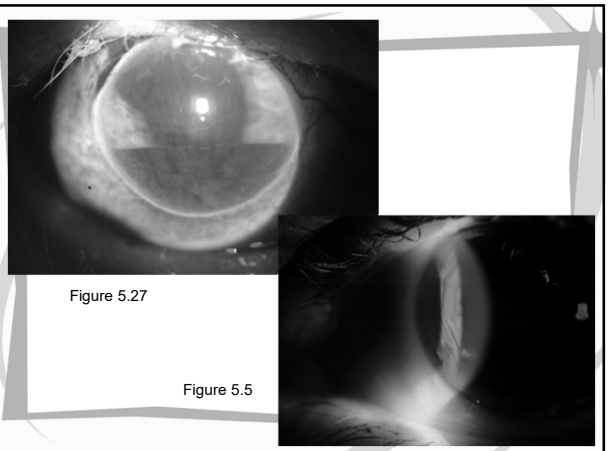


Figure 5.27

Figure 5.5

3

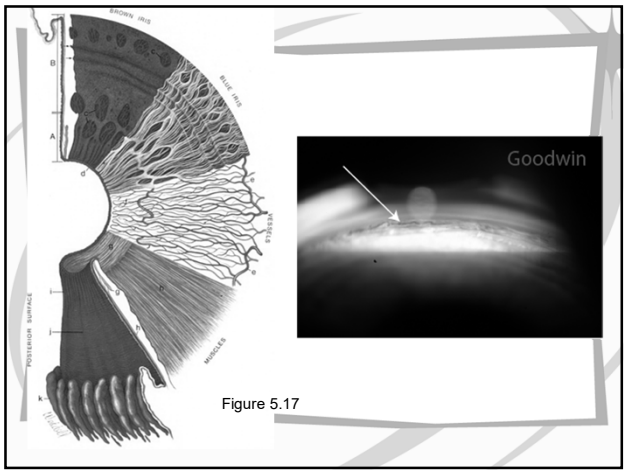
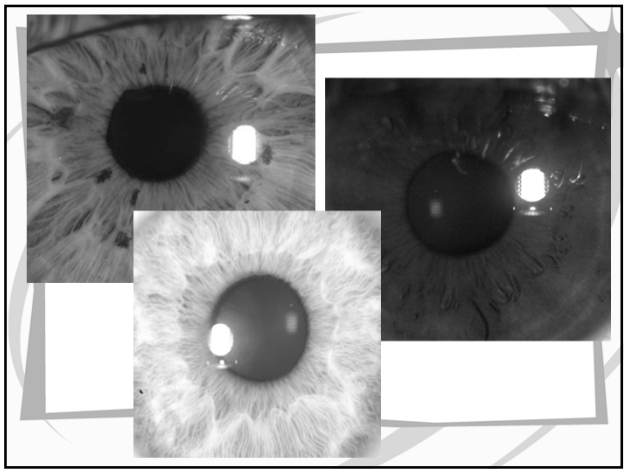



Figure 5.17

4



5

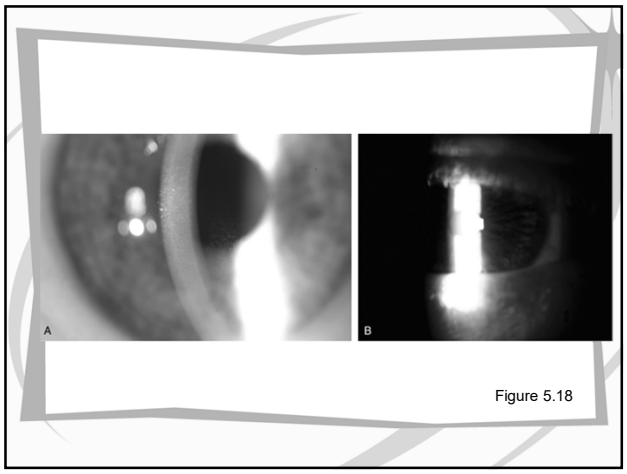
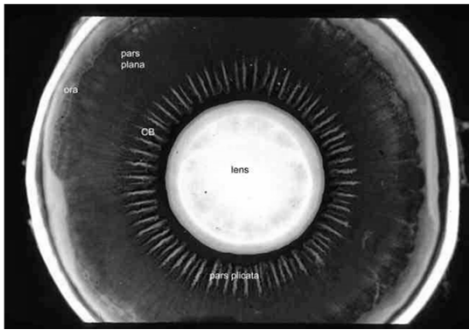



Figure 5.18

6

Pigmentation!
gets lighter and
we see red reflection
from retina




http://www.images.missionforvisionusa.org/

7

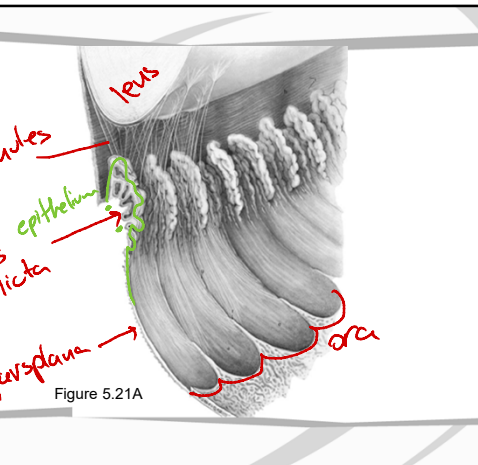



Figure 5.21A

8

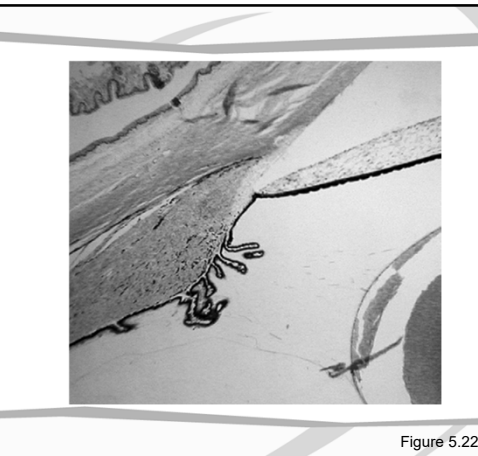


Figure 5.22

9

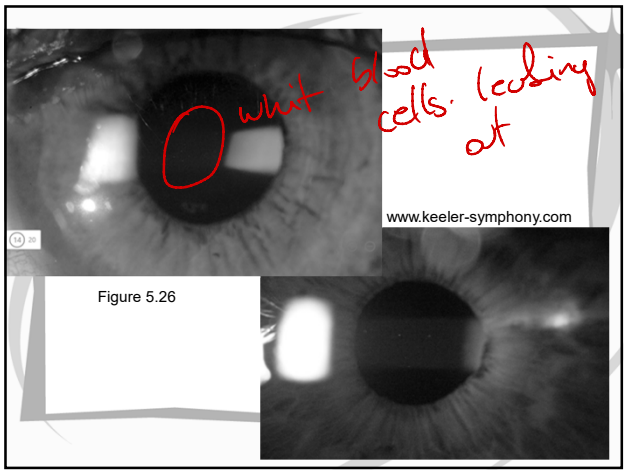



Figure 5.26

"Flares and glairs"

Protein in aqueous - like in the cinema the dust. It shouldn't be there!

UVEITIS (painful, red eyes, light sensitiv)

10

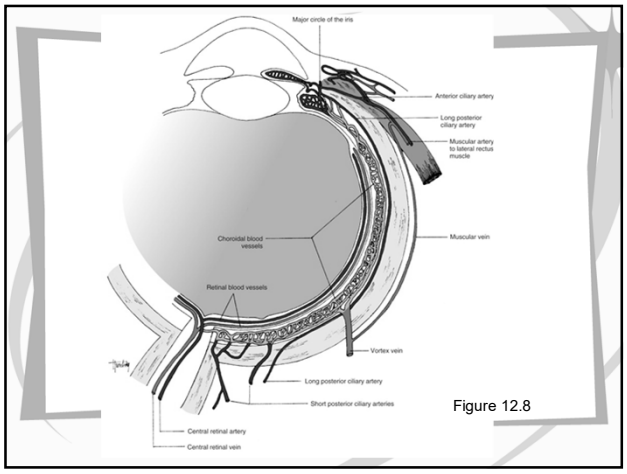



Figure 12.8

11

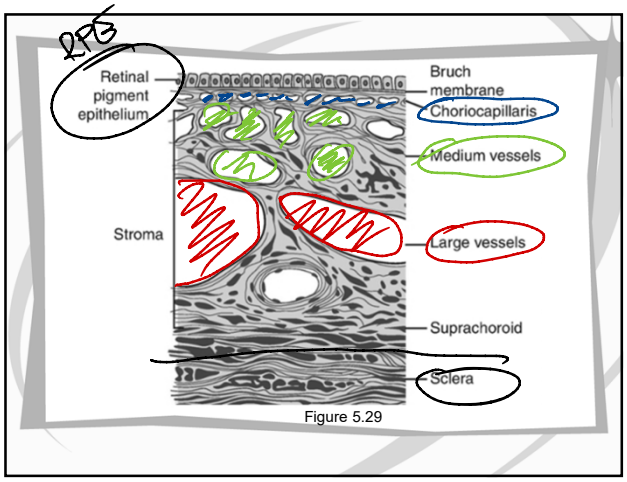



Figure 5.29

12

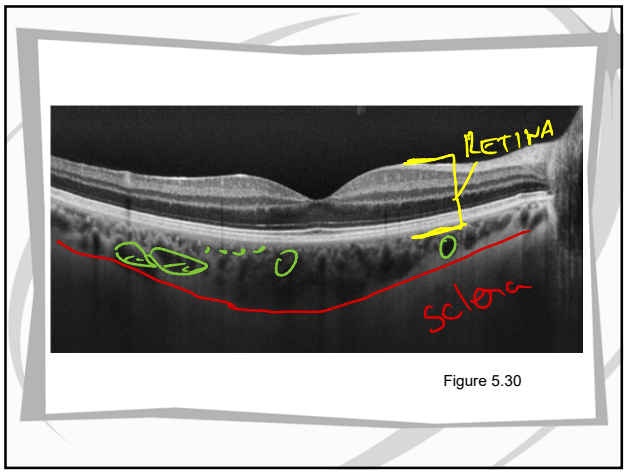



Figure 5.30

blood vessels

13

OCT of the retina

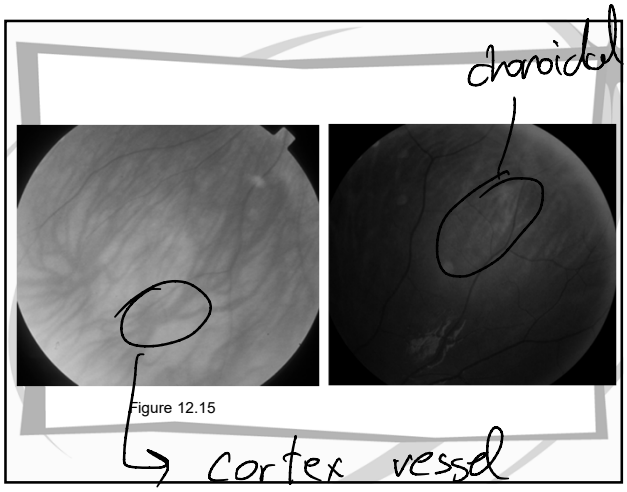



Figure 12.15

14

1. pic light skin color

2. pic darker skin color

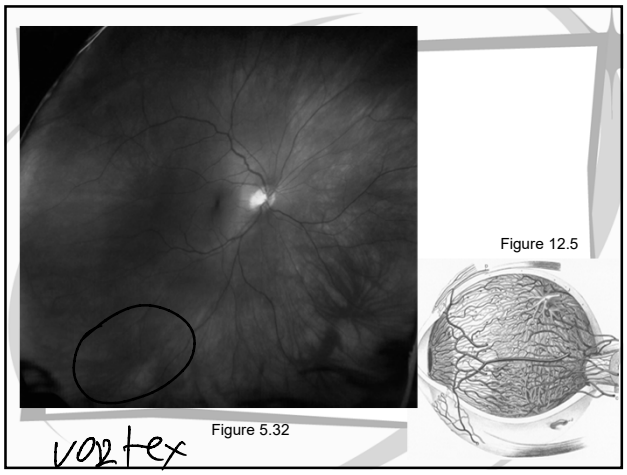



Figure 12.5

Figure 5.32

15

vein (dark red spots)



Figure 5.35

16

Yellow is abnormal
Age related macula deg.
Build up fescal lipids

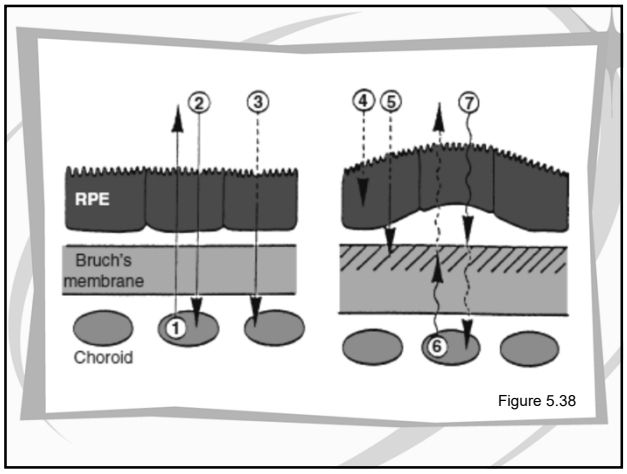



Figure 5.38

17

Age related macula degeneration!

18